PARTS OF A HUMAN
EAR

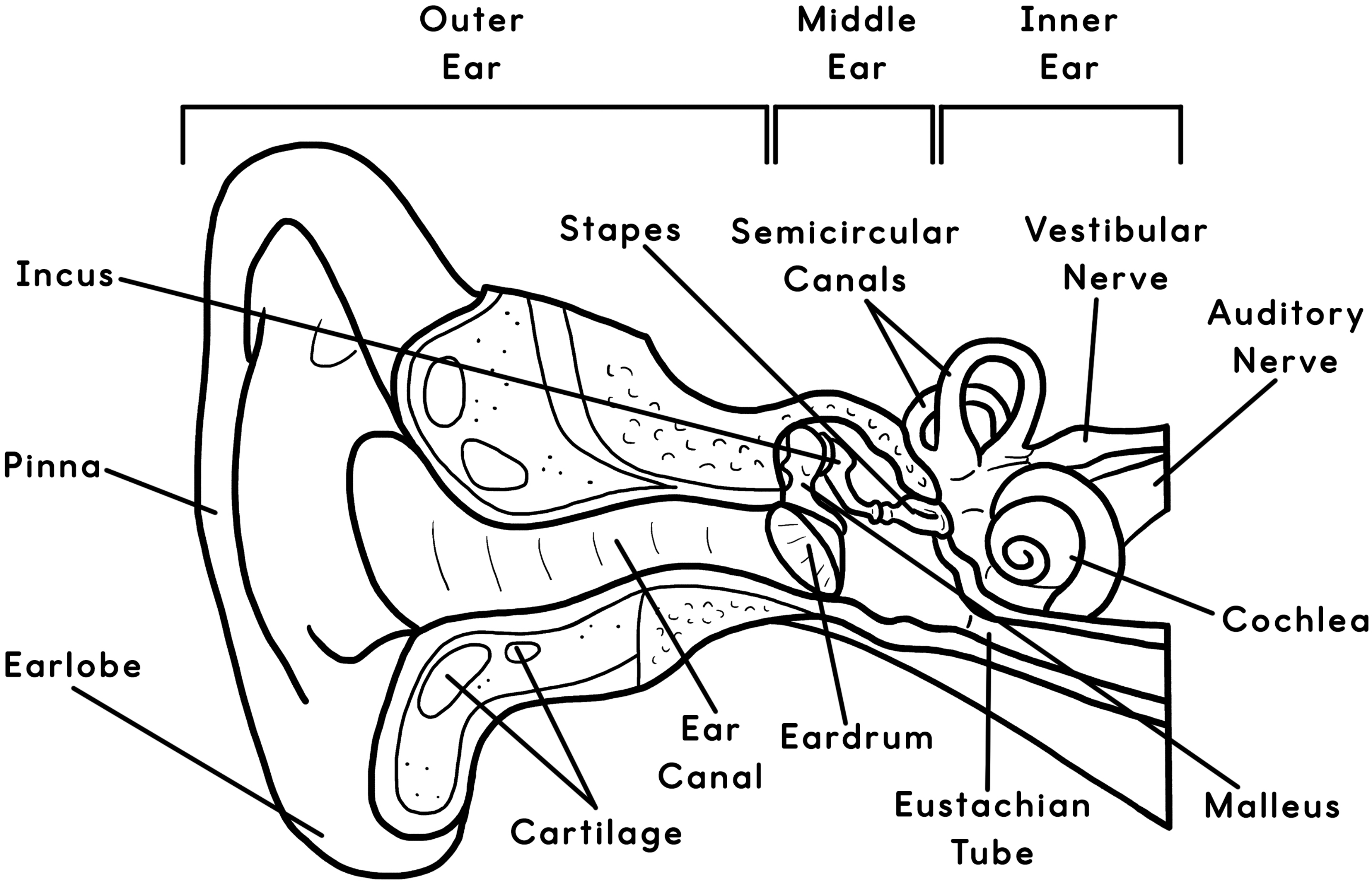
Outer Ear
Middle Ear
Inner Ear
Incus
Stapes
Semicircular Canals
Vestibular Nerve
Auditory Nerve
Pinna
Cochlea
Earlobe
Ear Canal
Eardrum
Cartilage
Eustachian Tube
Malleus

Images (c) Color Idea, KA Fonts