EAR

Word Search



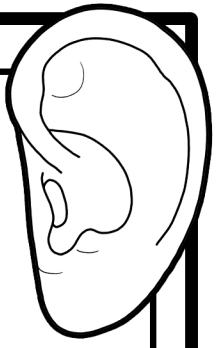

AUDITORY NERVE COCHLEA EARLOBE MALLEUS STAPES
 BRAIN EAR CANAL EUSTACHIAN PINNA VESTIBULAR
 CARTILAGE EARDRUM INCUS SOUND VIBRATION

V	Q	S	U	I	R	M	W	O	H	C	Y	D	J	L	T	G	I	P	H
K	S	E	P	A	T	S	Y	E	Z	U	L	K	N	I	A	R	B	U	V
M	H	F	W	J	U	X	B	C	A	W	R	V	U	F	E	I	V	S	E
D	K	K	W	A	V	C	P	V	Z	R	L	U	T	P	H	V	G	L	M
T	F	F	O	W	U	T	R	F	S	V	L	D	L	A	F	C	F	E	Z
G	H	K	C	W	U	D	C	J	K	Y	B	O	O	O	R	Y	N	A	B
A	N	U	D	M	S	P	I	Q	I	S	G	K	B	R	C	H	L	I	Z
N	F	K	R	K	B	K	I	T	E	T	Z	Q	G	E	V	U	K	E	S
A	R	V	A	I	E	Q	G	F	O	J	F	Z	D	M	V	E	U	U	D
E	Z	H	L	Z	U	M	P	P	H	R	V	T	T	W	Z	U	C	L	A
G	N	K	U	S	O	U	N	D	T	I	Y	H	Q	Q	H	N	E	E	L
A	A	C	B	B	J	Y	V	F	B	L	W	N	G	R	I	D	G	B	A
L	I	T	I	G	C	L	Z	R	H	D	L	C	E	C	D	F	X	U	N
I	H	M	T	V	C	R	A	F	W	J	A	F	S	R	S	N	T	X	A
T	C	U	S	N	S	T	P	G	L	E	T	P	F	A	V	E	E	T	C
R	A	R	E	V	I	K	Y	D	F	B	W	I	U	I	Q	E	V	S	R
A	T	D	V	O	Q	R	O	H	R	A	T	N	M	F	N	U	K	A	A
C	S	R	N	H	A	E	L	H	C	O	C	N	E	M	U	S	U	K	E
Y	U	A	L	Z	S	C	P	U	I	Y	Y	A	V	O	F	C	I	Z	T
Z	E	E	E	S	M	A	L	L	E	U	S	J	O	J	W	T	V	F	U



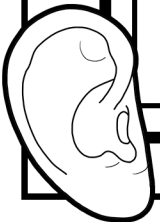

EAR

Word Search



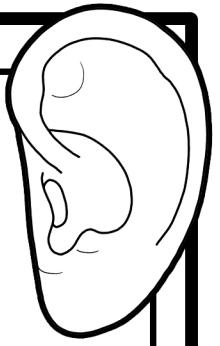

AUDITORY NERVE COCHLEA EARLOBE MALLEUS STAPES
 BRAIN EAR CANAL EUSTACHIAN PINNA VESTIBULAR
 CARTILAGE EARDRUM INCUS SOUND VIBRATION

V	Q	S	U	I	R	M	W	O	H	C	Y	D	J	L	T	G	I	P	H
K	S	E	P	A	T	S	Y	E	Z	U	L	K	N	I	A	R	B	U	V
M	H	F	W	J	U	X	B	C	A	W	R	V	U	F	E	I	V	S	E
D	K	K	W	A	V	C	P	V	Z	R	L	U	T	P	H	V	G	L	M
T	F	F	O	W	U	T	R	F	S	V	L	D	L	A	F	C	F	E	Z
G	H	K	C	W	U	D	C	J	K	Y	B	O	O	O	R	Y	N	A	B
A	N	U	D	M	S	P	I	Q	I	S	G	K	B	R	C	H	L	I	Z
N	F	K	R	K	B	K	I	T	E	T	Z	Q	G	E	V	U	K	E	S
A	R	V	A	I	E	Q	G	F	O	J	F	Z	D	M	V	E	U	U	D
E	Z	H	L	Z	U	M	P	P	H	R	V	T	T	W	Z	U	C	L	A
G	N	K	U	S	O	U	N	D	T	I	Y	H	Q	Q	H	N	E	E	L
A	A	C	B	B	J	Y	V	F	B	L	W	N	G	R	I	D	G	B	A
L	I	T	I	G	C	L	Z	R	H	D	L	C	E	C	D	F	X	U	N
I	H	M	T	V	C	R	A	F	W	J	A	F	S	R	S	N	T	X	A
T	C	U	S	N	S	T	P	G	L	E	T	P	F	A	V	E	E	T	C
R	A	R	E	V	I	K	Y	D	F	B	W	I	U	I	Q	E	V	S	R
A	T	D	V	O	Q	R	O	H	R	A	T	N	M	F	N	U	K	A	A
C	S	R	N	H	A	E	L	H	C	O	C	N	E	M	U	S	U	K	E
Y	U	A	L	Z	S	C	P	U	I	Y	Y	A	V	O	F	C	I	Z	T
Z	E	E	E	S	M	A	L	L	E	U	S	J	O	J	W	T	V	F	U

