Name: _____



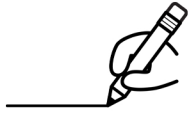

Draw a line from
each label to the
correct part.

PARTS OF THE HUMAN STOMACH

Longitudinal
Layer

Circular
Layer

Oblique
Layer

Lesser
Curvature

Duodenum

Pyloric
Sphincter

Pylorus

Esophagus

Cardia

Fundus

Body

Mucosa

Rugae

Greater
Curvature

