PARTS OF THE HUMAN **STOMACH**



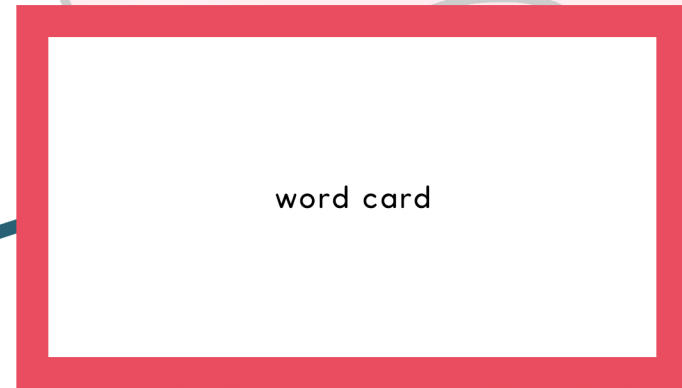

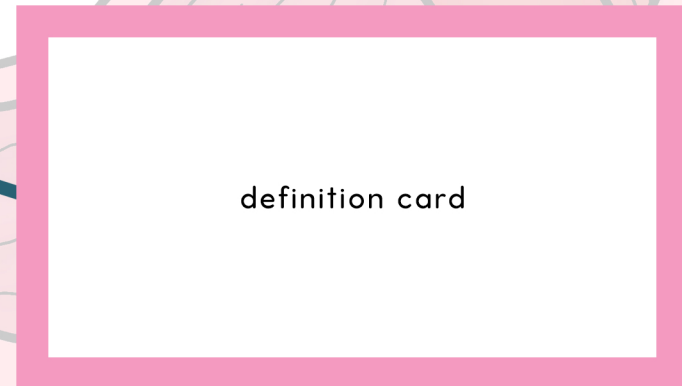

Place a picture card above.
Find the correct word card and
definition card to match the picture.

PARTS OF THE HUMAN STOMACH



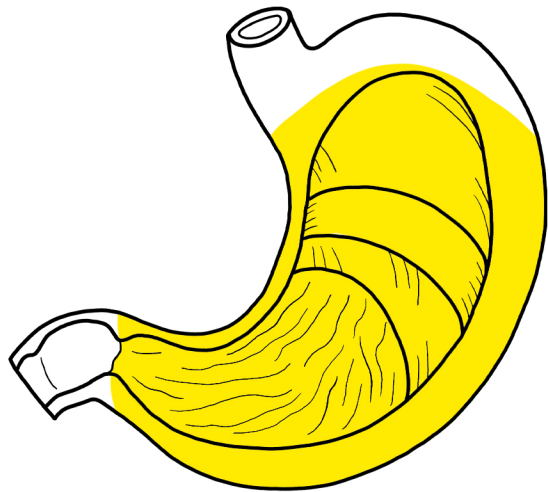

SUPERSTARWORKSHEETS.COM

PARTS OF THE HUMAN STOMACH



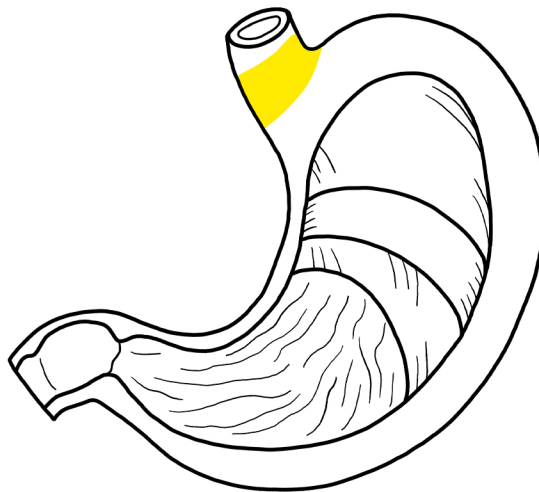

SUPERSTARWORKSHEETS.COM

PARTS OF THE HUMAN STOMACH



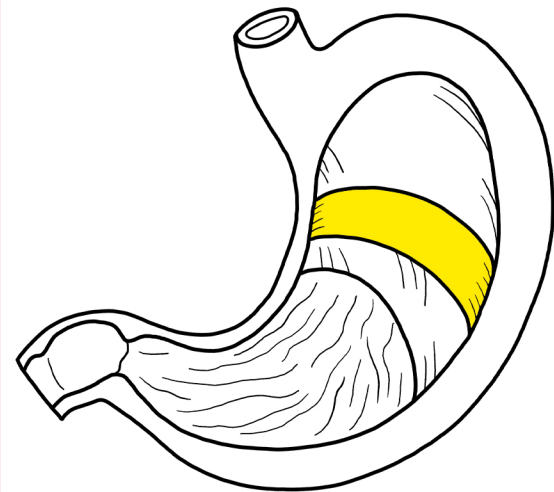

SUPERSTARWORKSHEETS.COM

PARTS OF THE HUMAN STOMACH

Body

SUPERSTARWORKSHEETS.COM

PARTS OF THE HUMAN STOMACH

Cardia

SUPERSTARWORKSHEETS.COM

PARTS OF THE HUMAN STOMACH

Circular
Layer

SUPERSTARWORKSHEETS.COM

PARTS OF THE HUMAN STOMACH

The main, middle
section of
the stomach.

SUPERSTARWORKSHEETS.COM

PARTS OF THE HUMAN STOMACH

The opening where
the esophagus connects
to the stomach.

SUPERSTARWORKSHEETS.COM

PARTS OF THE HUMAN STOMACH

The middle muscle layer
of the stomach wall,
wrapping around it.

SUPERSTARWORKSHEETS.COM

PARTS OF THE HUMAN STOMACH



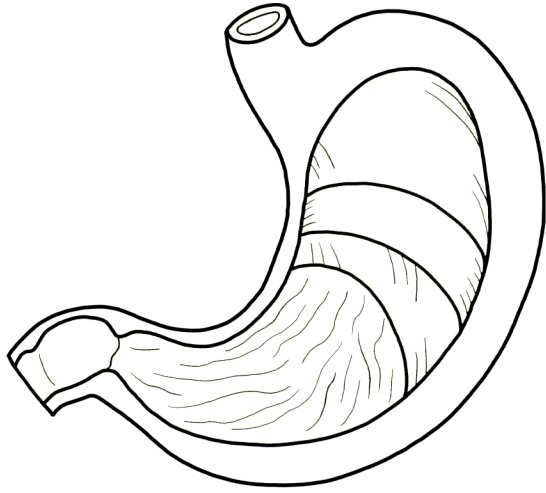

SUPERSTARWORKSHEETS.COM

PARTS OF THE HUMAN STOMACH



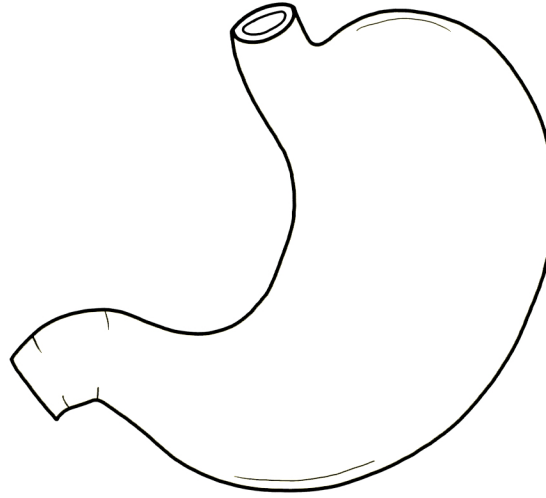

SUPERSTARWORKSHEETS.COM

PARTS OF THE HUMAN STOMACH

Internal Human Stomach

SUPERSTARWORKSHEETS.COM

PARTS OF THE HUMAN STOMACH

External Human Stomach

SUPERSTARWORKSHEETS.COM

PARTS OF THE HUMAN STOMACH

The internal view of the human stomach shows the inside of the organ, revealing its inner lining, rugae folds, and specialized tissue layers.

SUPERSTARWORKSHEETS.COM

PARTS OF THE HUMAN STOMACH

The stomach is a muscular organ that breaks down food during digestion. It is located in the upper abdomen, below the diaphragm.

SUPERSTARWORKSHEETS.COM

PARTS OF THE HUMAN STOMACH



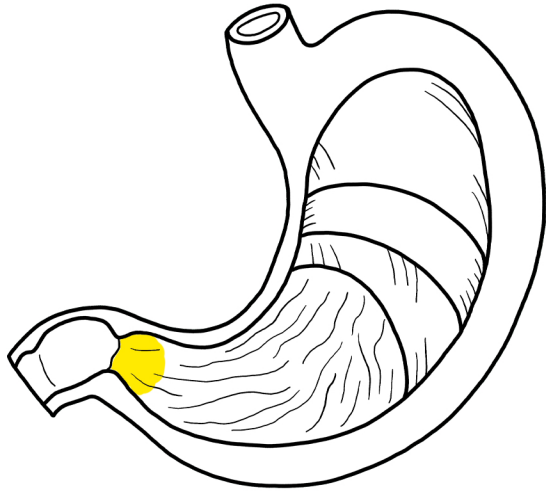

SUPERSTARWORKSHEETS.COM

PARTS OF THE HUMAN STOMACH



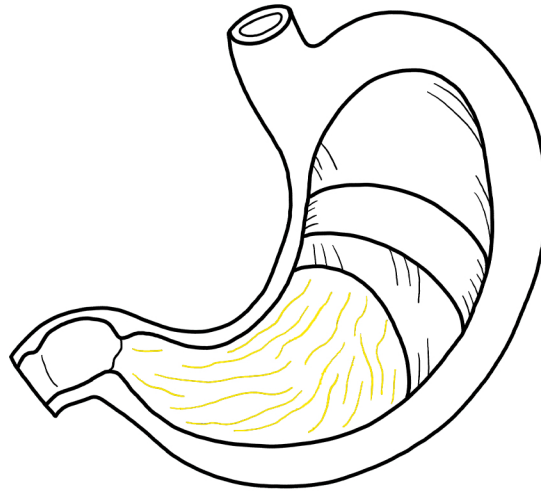

SUPERSTARWORKSHEETS.COM

PARTS OF THE HUMAN STOMACH

Pylorus

SUPERSTARWORKSHEETS.COM

PARTS OF THE HUMAN STOMACH

Rugae

SUPERSTARWORKSHEETS.COM

PARTS OF THE HUMAN STOMACH

The narrow end of the stomach that connects to the small intestine.

SUPERSTARWORKSHEETS.COM

PARTS OF THE HUMAN STOMACH

The folds in the stomach's inner lining that let it stretch as it fills.

SUPERSTARWORKSHEETS.COM

PARTS OF THE HUMAN STOMACH



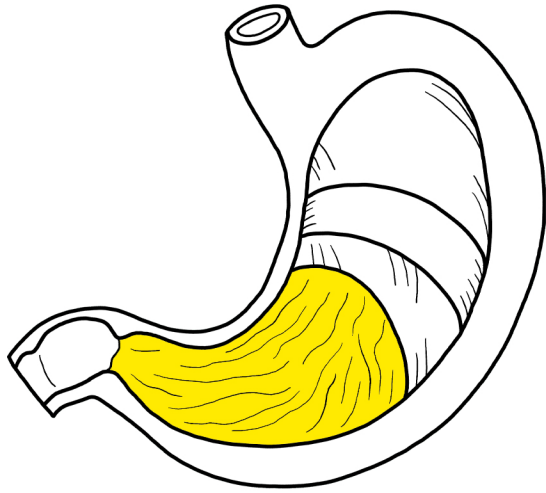

SUPERSTARWORKSHEETS.COM

PARTS OF THE HUMAN STOMACH



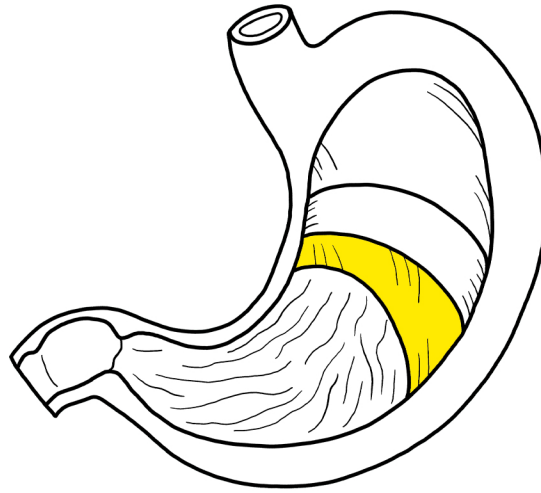

SUPERSTARWORKSHEETS.COM

PARTS OF THE HUMAN STOMACH



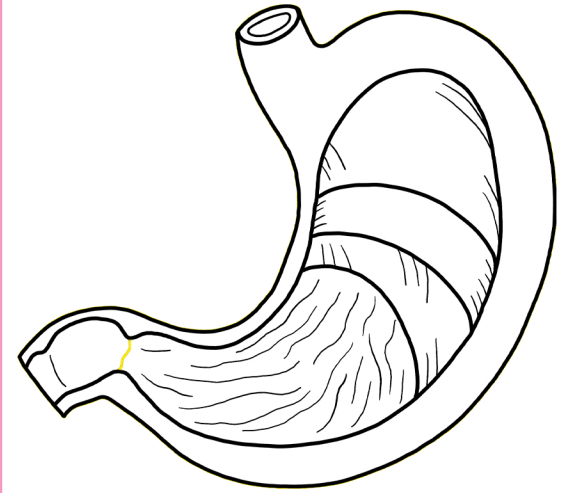

SUPERSTARWORKSHEETS.COM

PARTS OF THE HUMAN STOMACH

Mucosa

SUPERSTARWORKSHEETS.COM

PARTS OF THE HUMAN STOMACH

Oblique Layer

SUPERSTARWORKSHEETS.COM

PARTS OF THE HUMAN STOMACH

Pyloric Sphincter

SUPERSTARWORKSHEETS.COM

PARTS OF THE HUMAN STOMACH

The inner lining
of the stomach.

SUPERSTARWORKSHEETS.COM

PARTS OF THE HUMAN STOMACH

The innermost muscle layer
of the stomach wall,
running at an angle; unique
to the stomach among
digestive organs.

SUPERSTARWORKSHEETS.COM

PARTS OF THE HUMAN STOMACH

The ring of muscle
that controls food
leaving the stomach
through the pylorus.

SUPERSTARWORKSHEETS.COM



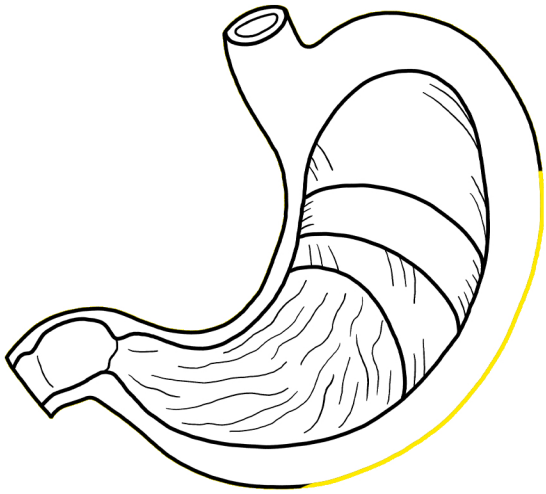

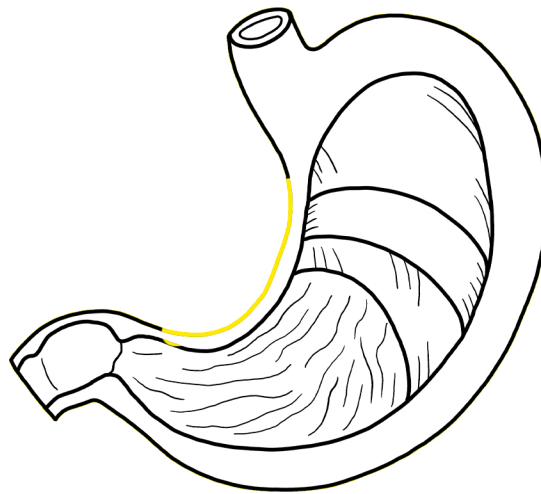

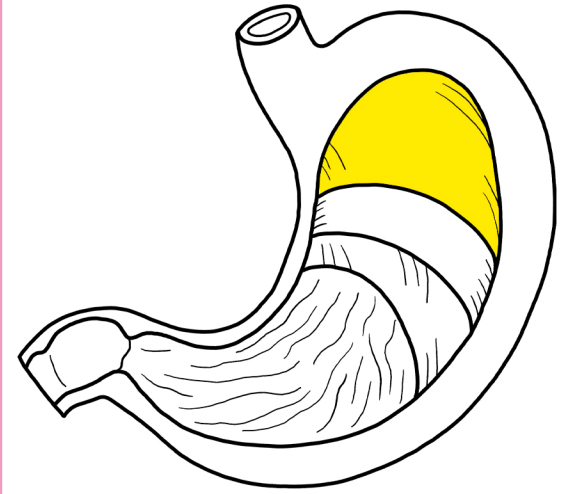

**Greater
Curvature**

**Lesser
Curvature**

**Longitudinal
Layer**

The longer, outer
curved edge
of the stomach.

The shorter, inner
curved edge
of the stomach.

The outer muscle layer
of the stomach wall,
running top to bottom.

PARTS OF THE HUMAN STOMACH



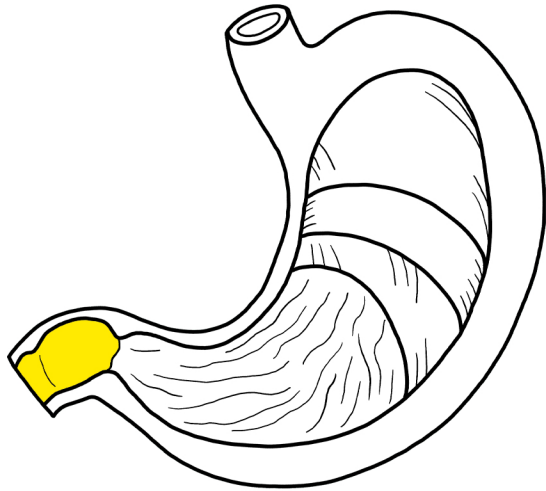

SUPERSTARWORKSHEETS.COM

PARTS OF THE HUMAN STOMACH



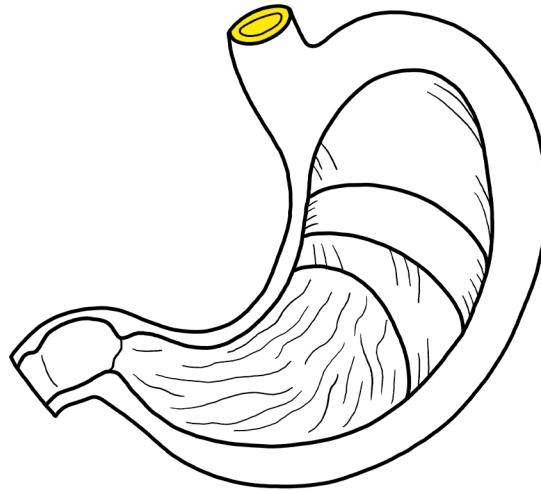

SUPERSTARWORKSHEETS.COM

PARTS OF THE HUMAN STOMACH



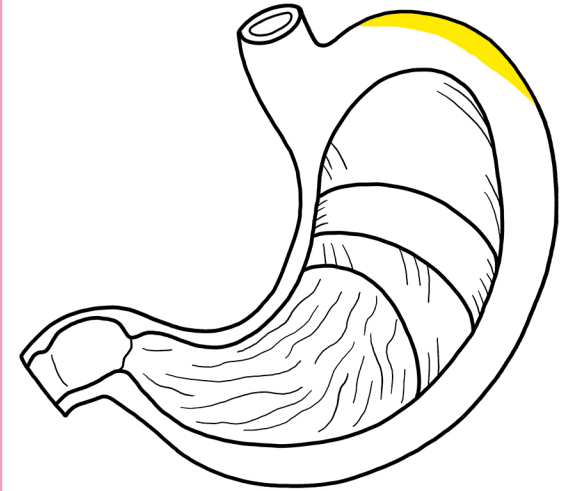

SUPERSTARWORKSHEETS.COM

PARTS OF THE HUMAN STOMACH

Duodenum

SUPERSTARWORKSHEETS.COM

PARTS OF THE HUMAN STOMACH

Esophagus

SUPERSTARWORKSHEETS.COM

PARTS OF THE HUMAN STOMACH

Fundus

SUPERSTARWORKSHEETS.COM

PARTS OF THE HUMAN STOMACH

The first section of the small intestine, right after the stomach.

SUPERSTARWORKSHEETS.COM

PARTS OF THE HUMAN STOMACH

The tube that carries food from your mouth down to your stomach.

SUPERSTARWORKSHEETS.COM

PARTS OF THE HUMAN STOMACH

The upper, rounded part of the stomach.

SUPERSTARWORKSHEETS.COM