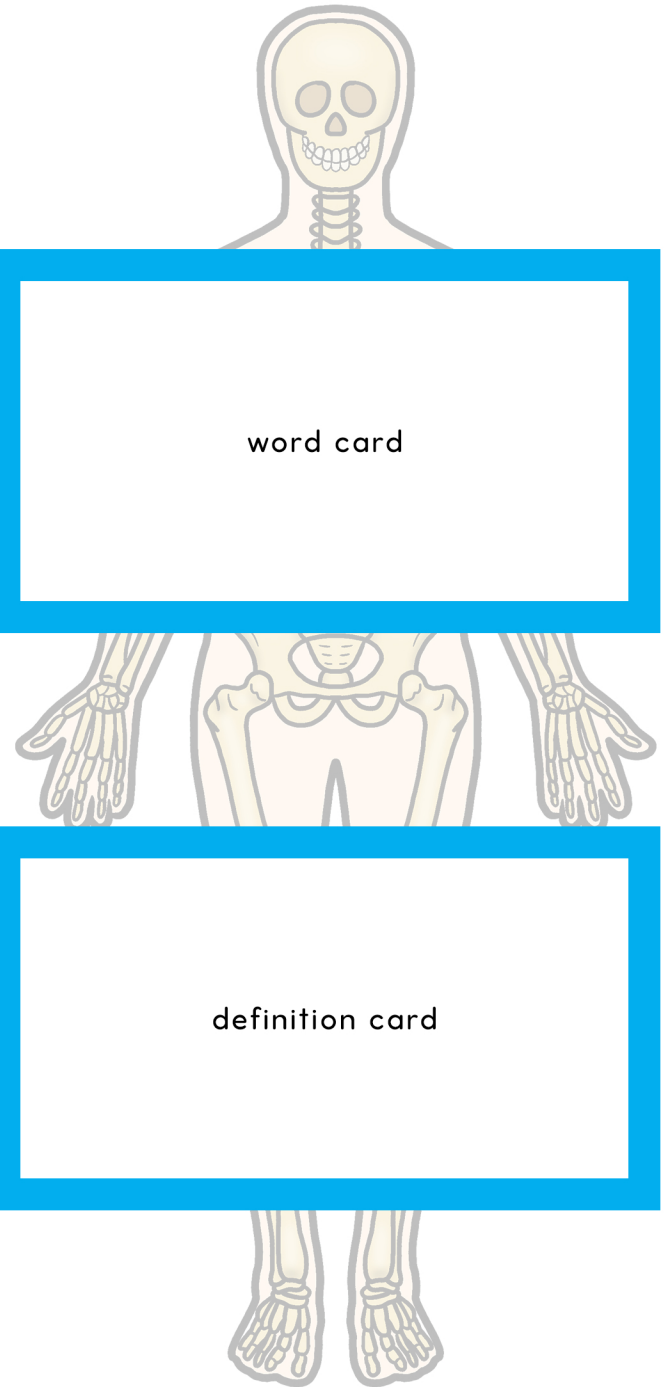
PARTS OF THE SKELETAL SYSTEM

picture card

word card

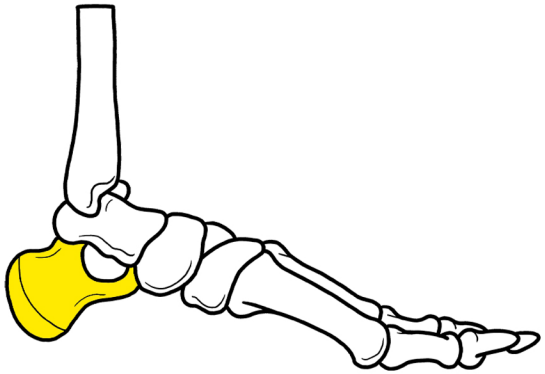
definition card



Place a picture card above.
Find the correct word card and
definition card to match the picture.

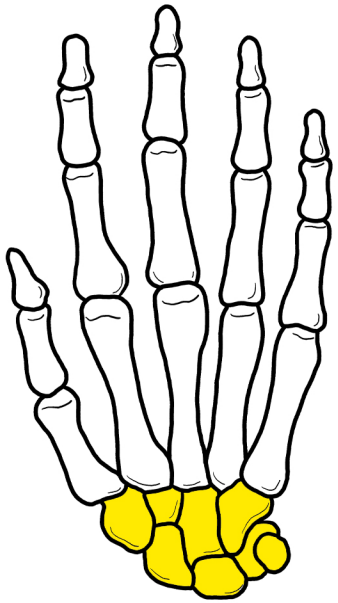
Images (c) Color Idea, KA Fonts

PARTS OF THE SKELETAL SYSTEM



SUPERSTARWORKSHEETS.COM

PARTS OF THE SKELETAL SYSTEM



SUPERSTARWORKSHEETS.COM

PARTS OF THE SKELETAL SYSTEM



SUPERSTARWORKSHEETS.COM

PARTS OF THE SKELETAL SYSTEM

Calcaneus

SUPERSTARWORKSHEETS.COM

PARTS OF THE SKELETAL SYSTEM

Carpals

SUPERSTARWORKSHEETS.COM

PARTS OF THE SKELETAL SYSTEM

Cervical Vertebrae

SUPERSTARWORKSHEETS.COM

PARTS OF THE SKELETAL SYSTEM

The heel bone; the largest bone in the foot.

SUPERSTARWORKSHEETS.COM

PARTS OF THE SKELETAL SYSTEM

The eight small bones of the wrist.

SUPERSTARWORKSHEETS.COM

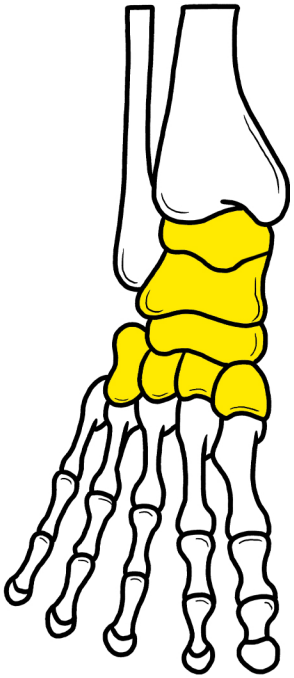
PARTS OF THE SKELETAL SYSTEM

The seven vertebrae in the neck.

SUPERSTARWORKSHEETS.COM

Images (c) Color Idea. KA Fonts

PARTS OF THE SKELETAL SYSTEM



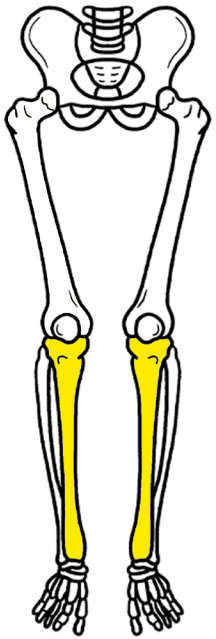
SUPERSTARWORKSHEETS.COM

PARTS OF THE SKELETAL SYSTEM



SUPERSTARWORKSHEETS.COM

PARTS OF THE SKELETAL SYSTEM



SUPERSTARWORKSHEETS.COM

PARTS OF THE SKELETAL SYSTEM

Tarsals

SUPERSTARWORKSHEETS.COM

PARTS OF THE SKELETAL SYSTEM

Thoracic Vertebrae

SUPERSTARWORKSHEETS.COM

PARTS OF THE SKELETAL SYSTEM

Tibia

SUPERSTARWORKSHEETS.COM

PARTS OF THE SKELETAL SYSTEM

The seven bones of the ankle and back of the foot.

SUPERSTARWORKSHEETS.COM

PARTS OF THE SKELETAL SYSTEM

The twelve vertebrae in the upper back, where the ribs attach.

SUPERSTARWORKSHEETS.COM

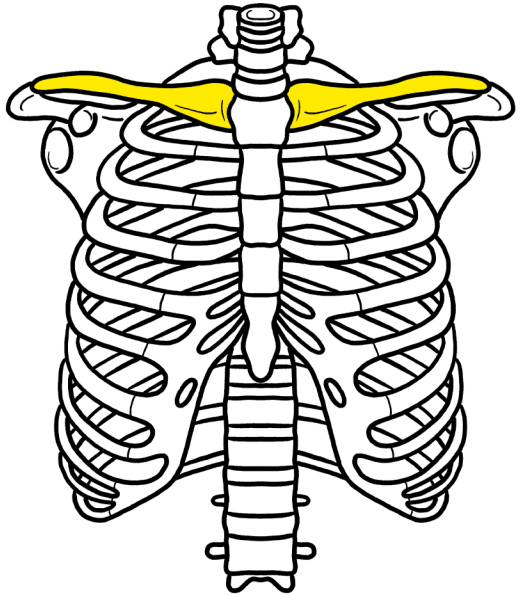
PARTS OF THE SKELETAL SYSTEM

The shinbone; the larger bone of the lower leg.

SUPERSTARWORKSHEETS.COM

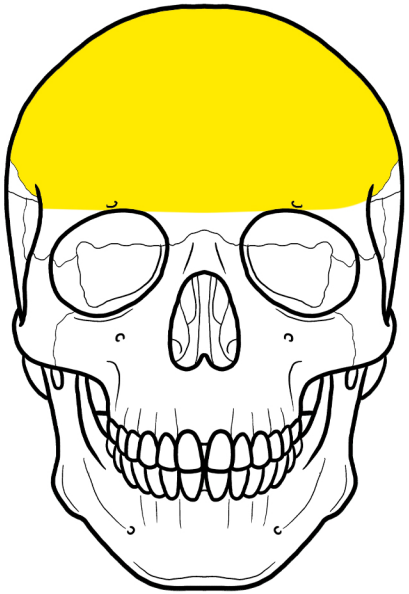
Images (c) Color Idea, KA Fonts

PARTS OF THE SKELETAL SYSTEM



SUPERSTARWORKSHEETS.COM

PARTS OF THE SKELETAL SYSTEM



SUPERSTARWORKSHEETS.COM

PARTS OF THE SKELETAL SYSTEM



SUPERSTARWORKSHEETS.COM

PARTS OF THE SKELETAL SYSTEM

Clavicle

SUPERSTARWORKSHEETS.COM

PARTS OF THE SKELETAL SYSTEM

Cranium

SUPERSTARWORKSHEETS.COM

PARTS OF THE SKELETAL SYSTEM

Coccyx

SUPERSTARWORKSHEETS.COM

PARTS OF THE SKELETAL SYSTEM

The collarbone; a long, thin bone that connects the arm to the body at the shoulder.

SUPERSTARWORKSHEETS.COM

PARTS OF THE SKELETAL SYSTEM

The rounded part of the skull that surrounds and protects the brain.

SUPERSTARWORKSHEETS.COM

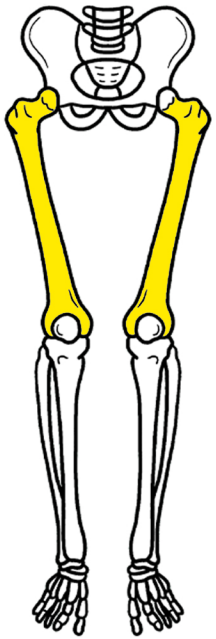
PARTS OF THE SKELETAL SYSTEM

The tailbone; small fused bones at the very bottom of the spine.

SUPERSTARWORKSHEETS.COM

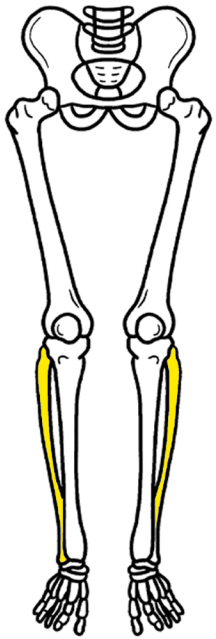
Images (c) Color Idea. KA Fonts

PARTS OF THE SKELETAL SYSTEM



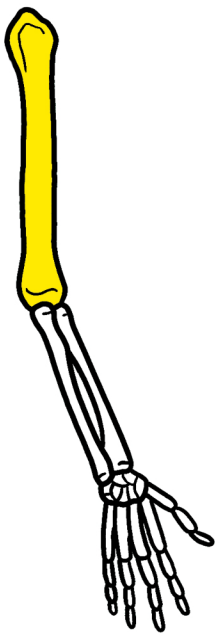
SUPERSTARWORKSHEETS.COM

PARTS OF THE SKELETAL SYSTEM



SUPERSTARWORKSHEETS.COM

PARTS OF THE SKELETAL SYSTEM



SUPERSTARWORKSHEETS.COM

PARTS OF THE SKELETAL SYSTEM

Femur

SUPERSTARWORKSHEETS.COM

PARTS OF THE SKELETAL SYSTEM

Fibula

SUPERSTARWORKSHEETS.COM

PARTS OF THE SKELETAL SYSTEM

Humerus

SUPERSTARWORKSHEETS.COM

PARTS OF THE SKELETAL SYSTEM

The thigh bone; the longest and strongest bone in the body.

SUPERSTARWORKSHEETS.COM

PARTS OF THE SKELETAL SYSTEM

The thin bone on the outer side of the lower leg, next to the tibia.

SUPERSTARWORKSHEETS.COM

PARTS OF THE SKELETAL SYSTEM

The long bone of the upper arm, from the shoulder to the elbow.

SUPERSTARWORKSHEETS.COM

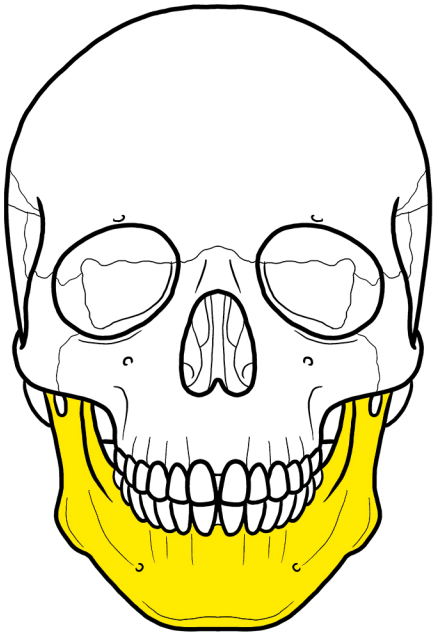
Images (c) Color Idea, KA Fonts

PARTS OF THE SKELETAL SYSTEM



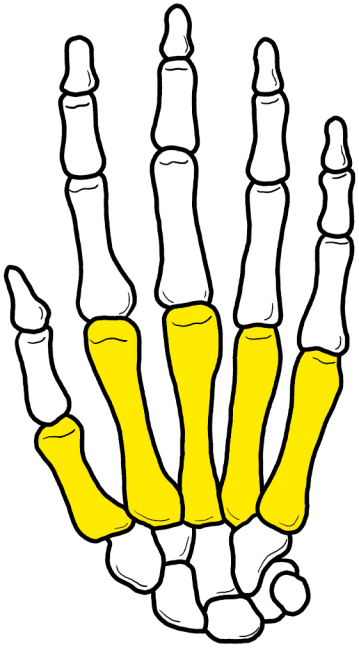
SUPERSTARWORKSHEETS.COM

PARTS OF THE SKELETAL SYSTEM



SUPERSTARWORKSHEETS.COM

PARTS OF THE SKELETAL SYSTEM



SUPERSTARWORKSHEETS.COM

PARTS OF THE SKELETAL SYSTEM

Lumbar Vertebrae

SUPERSTARWORKSHEETS.COM

PARTS OF THE SKELETAL SYSTEM

Mandible

SUPERSTARWORKSHEETS.COM

PARTS OF THE SKELETAL SYSTEM

Metacarpals

SUPERSTARWORKSHEETS.COM

PARTS OF THE SKELETAL SYSTEM

The five large vertebrae in the lower back that carry most of the body's weight.

SUPERSTARWORKSHEETS.COM

PARTS OF THE SKELETAL SYSTEM

The lower jawbone; the only bone in the skull that moves.

SUPERSTARWORKSHEETS.COM

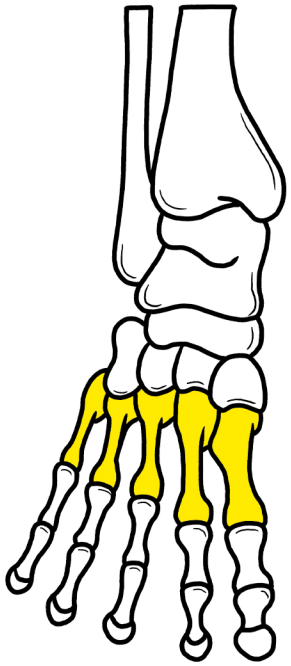
PARTS OF THE SKELETAL SYSTEM

The five bones of the palm that connect the wrist to the fingers.

SUPERSTARWORKSHEETS.COM

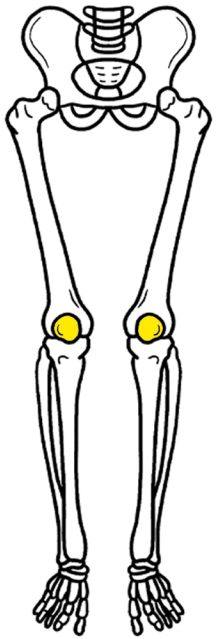
Images (c) Color Idea, KA Fonts

PARTS OF THE SKELETAL SYSTEM



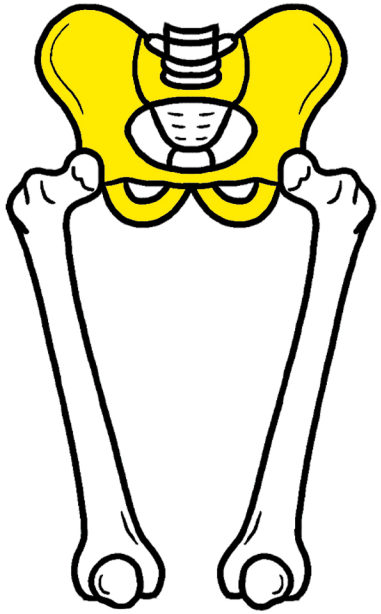
SUPERSTARWORKSHEETS.COM

PARTS OF THE SKELETAL SYSTEM



SUPERSTARWORKSHEETS.COM

PARTS OF THE SKELETAL SYSTEM



SUPERSTARWORKSHEETS.COM

PARTS OF THE SKELETAL SYSTEM

Metatarsals

SUPERSTARWORKSHEETS.COM

PARTS OF THE SKELETAL SYSTEM

Patella

SUPERSTARWORKSHEETS.COM

PARTS OF THE SKELETAL SYSTEM

Pelvis

SUPERSTARWORKSHEETS.COM

PARTS OF THE SKELETAL SYSTEM

The five long bones of the foot that connect the ankle to the toes.

SUPERSTARWORKSHEETS.COM

PARTS OF THE SKELETAL SYSTEM

The kneecap; a small bone that protects the front of the knee joint.

SUPERSTARWORKSHEETS.COM

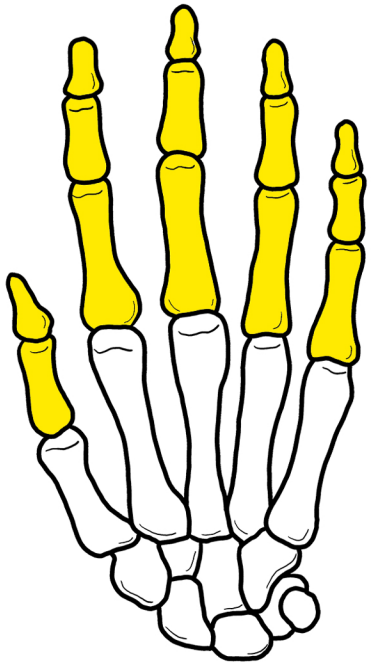
PARTS OF THE SKELETAL SYSTEM

The bowl-shaped group of hip bones that supports the upper body and connects the spine to the legs.

SUPERSTARWORKSHEETS.COM

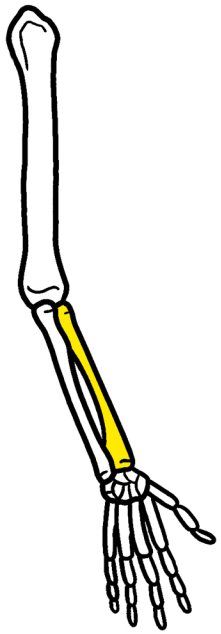
Images (c) Color Idea. KA Fonts

PARTS OF THE SKELETAL SYSTEM



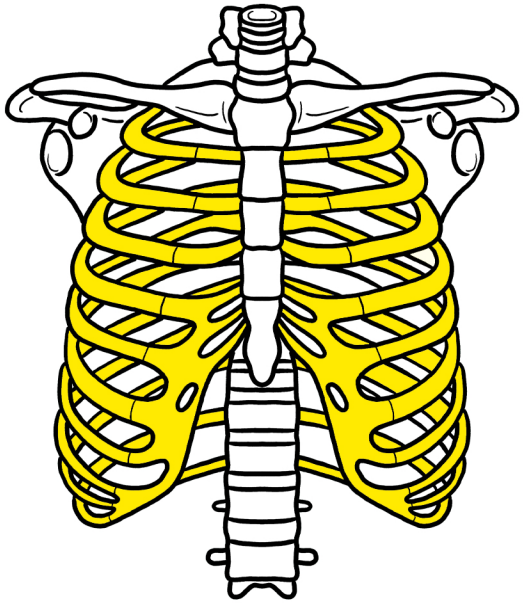
SUPERSTARWORKSHEETS.COM

PARTS OF THE SKELETAL SYSTEM



SUPERSTARWORKSHEETS.COM

PARTS OF THE SKELETAL SYSTEM



SUPERSTARWORKSHEETS.COM

PARTS OF THE SKELETAL SYSTEM

Phalanges

SUPERSTARWORKSHEETS.COM

PARTS OF THE SKELETAL SYSTEM

Radius

SUPERSTARWORKSHEETS.COM

PARTS OF THE SKELETAL SYSTEM

Rib Cage

SUPERSTARWORKSHEETS.COM

PARTS OF THE SKELETAL SYSTEM

The bones of the fingers and toes.

SUPERSTARWORKSHEETS.COM

PARTS OF THE SKELETAL SYSTEM

The forearm bone on the thumb side.

SUPERSTARWORKSHEETS.COM

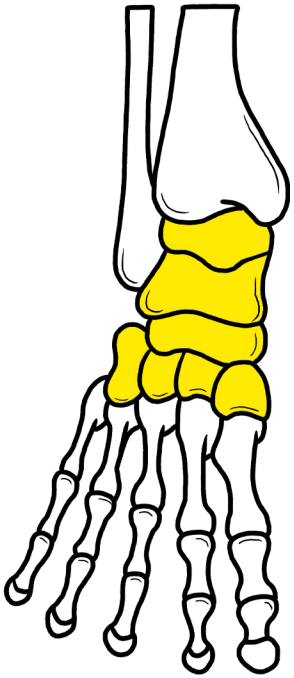
PARTS OF THE SKELETAL SYSTEM

The set of curved rib bones that forms a cage around the heart and lungs to protect them.

SUPERSTARWORKSHEETS.COM

Images (c) Color Idea. KA Fonts

PARTS OF THE SKELETAL SYSTEM



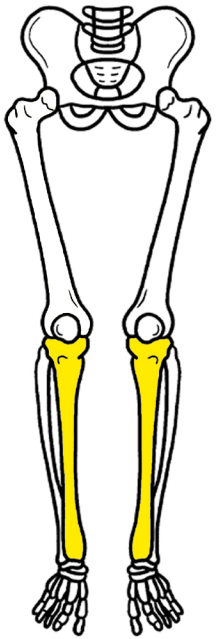
SUPERSTARWORKSHEETS.COM

PARTS OF THE SKELETAL SYSTEM



SUPERSTARWORKSHEETS.COM

PARTS OF THE SKELETAL SYSTEM



SUPERSTARWORKSHEETS.COM

PARTS OF THE SKELETAL SYSTEM

Tarsals

SUPERSTARWORKSHEETS.COM

PARTS OF THE SKELETAL SYSTEM

Thoracic Vertebrae

SUPERSTARWORKSHEETS.COM

PARTS OF THE SKELETAL SYSTEM

Tibia

SUPERSTARWORKSHEETS.COM

PARTS OF THE SKELETAL SYSTEM

The seven bones of the ankle and back of the foot.

SUPERSTARWORKSHEETS.COM

PARTS OF THE SKELETAL SYSTEM

The twelve vertebrae in the upper back, where the ribs attach.

SUPERSTARWORKSHEETS.COM

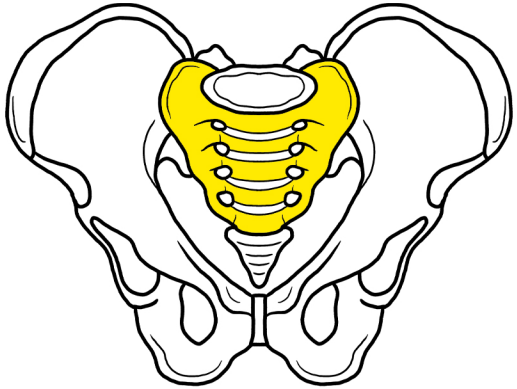
PARTS OF THE SKELETAL SYSTEM

The shinbone; the larger bone of the lower leg.

SUPERSTARWORKSHEETS.COM

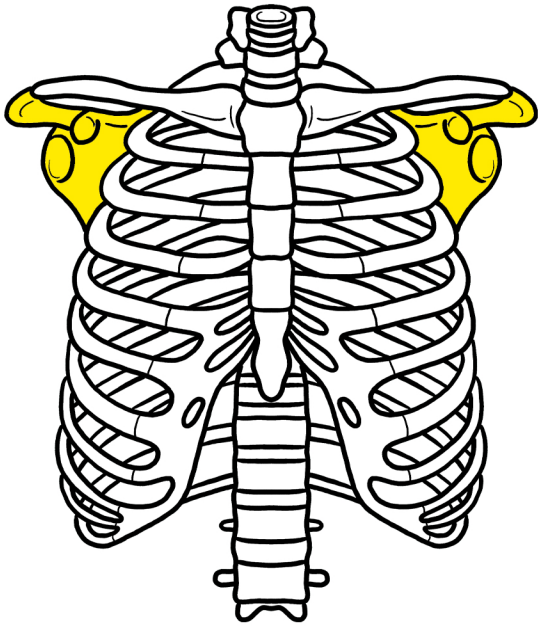
Images (c) Color Idea, KA Fonts

PARTS OF THE SKELETAL SYSTEM



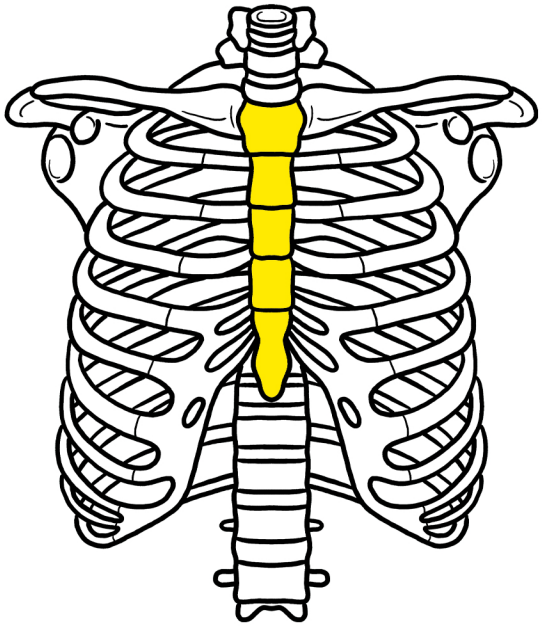
SUPERSTARWORKSHEETS.COM

PARTS OF THE SKELETAL SYSTEM



SUPERSTARWORKSHEETS.COM

PARTS OF THE SKELETAL SYSTEM



SUPERSTARWORKSHEETS.COM

PARTS OF THE SKELETAL SYSTEM

Sacrum

SUPERSTARWORKSHEETS.COM

PARTS OF THE SKELETAL SYSTEM

Scapula

SUPERSTARWORKSHEETS.COM

PARTS OF THE SKELETAL SYSTEM

Sternum

SUPERSTARWORKSHEETS.COM

PARTS OF THE SKELETAL SYSTEM

A triangle-shaped bone at the base of the spine, made of fused vertebrae, that connects the spine to the pelvis.

SUPERSTARWORKSHEETS.COM

PARTS OF THE SKELETAL SYSTEM

The shoulder blade; a flat, triangle-shaped bone on the upper back.

SUPERSTARWORKSHEETS.COM

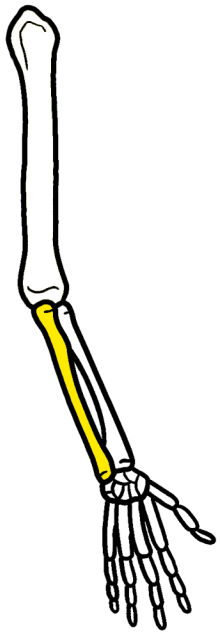
PARTS OF THE SKELETAL SYSTEM

The breastbone; a flat bone in the center of the chest where most ribs attach.

SUPERSTARWORKSHEETS.COM

Images (c) Color Idea. KA Fonts

PARTS OF THE SKELETAL SYSTEM



SUPERSTARWORKSHEETS.COM

PARTS OF THE SKELETAL SYSTEM

Ulna

SUPERSTARWORKSHEETS.COM

PARTS OF THE SKELETAL SYSTEM

The forearm bone on the pinky side; it forms the point of the elbow.

SUPERSTARWORKSHEETS.COM

Images (c) Color Idea. KA Fonts